CONTINUING EDUCATION

RESTORATIVE PERIODONTICS

Bleaching the Single Dark Tooth

Changing the color of just one anterior tooth presents unique challenges. *By* Van B. Haywood, DMD | Anthony J. DiAngelis, DMD, MPH

ABSTRACT

Single dark teeth represent a major challenge to obtain best esthetic outcome in a patient's smile. Treatment options may include single crowns, veneers, bonding, or bleaching. Bleaching is the most conservative option to consider, but the potential for a successful outcome varies based on the cause and extent of the discoloration.

hen a patient

presents with

either intrin-

sic or extrin-

sicstainingor

discoloration and seems to be a candidate for tooth bleaching, there is a variety of factors and options for the clinician to consider. What is the cause for the discoloration? Is there tooth trauma involved, or has the affected tooth been endodontically treated? What is the best delivery method for the patient's lifestyle, financial situation, and commitment level to home care? Single dark teeth present a unique challenge for color change and the clinician



VAN B. HAYWOOD, DMD

Professor Director of Dental Continuing Education Department of Oral Rehabilitation School of Dentistry Medical College of Georgia Augusta, Georgia



ANTHONY J. DIANGELIS, DMD, MPH

Chief Department of Dentistry Hennepin County Medical Center *Minneapolis, Minnesota*

Professor University of Minnesota *Minneapolis, Minnesota* must be aware of the basic principles of changing the color of one or more teeth in order to implement a successful treatment plan.

The Initial Examination

The first and most important consideration is to determine the cause of the tooth discoloration. A clinical examination is conducted, which includes evaluation of the color of the teeth and the adjacent gingiva (Figure 1). Additionally, transillumination, radiographs, and pulp testing may be appropriate. Radiographs should always be taken of a single dark tooth, as teeth can undergo pulpal necrosis without any other symptom than becoming dark (Figure 2). From this examination, the determination is made of whether the tooth is vital or not. A vital tooth may be darker due to trauma and resultant bleeding into the dental tubules without loss of vitality. Vital teeth may also discolor from internal or external resorption, calcific metamorphosis, as well as decay or leaking restorations on the proximal or lingual surfaces. A non-vital tooth may have become darker from the same reasons as a vital tooth, but also have experienced pulpal death. A tooth that has received endodontic treatment may also later darken, especially if there is a poor seal of the endodontic access opening (Figure 3).

Even if a tooth tests as non-vital, it may not require endodontic therapy. If there is no radiographic evidence of pathology and no clinical symptoms, then there is no reason to initiate endodontic therapy based on vitality testing alone. Often single dark teeth are the result of trauma, which should be determined in the dental history. It can take anywhere from 1 to 20 years after the trauma before any pulpal problems develop.

Additional considerations for the single dark tooth are the color of the gingival tissues around the tooth, as well as whether there is any root structure visible due to recession. A smile analysis is used to determine these conditions as well as the movement of the lip during smiling and whether a "gummy smile" exists. The dentin in the root is different from the dentin in the anatomic crown, and does not bleach well if at all, regardless of whether internal or external bleaching is attempted. Also, discolorations of the gingiva may cause a tooth that may be a perfect color match to not be harmonious. Either of these conditions is magnified if the lip exposes much of the root or gingiva because of a hyperactive lip or gummy smile.

Trauma and Calcific Metamorphosis

Many studies suggest that the prevalence of traumatic dental injuries (TDI) is high, although significant variation occurs between countries, populations. age, and gender.¹⁻⁴ Epidemiological studies, while not always comparable, support the growing body of evidence that TDIs represent a significant challenge for clinicians.⁵ A study by Koste and colleagues reported that 25% of 6- to 50-year-olds in the United States had experienced a TDI.6 Approximately 30% of children have sustained a TDI to their primary dentition, and 25% of all school-aged children have experienced a TDI.7-9 Other reports document that luxations represent the majority of primary teeth injuries, whereas crown fractures constitute the most commonly

Learning Objectives

- identify the causes of tooth discoloration in the initial examination.
- discuss how tooth trauma impacts the approach to tooth bleaching.
- discuss how endodontic treatment impacts the approach to tooth bleaching.
- describe each possible bleaching approach, the indications for each, and its benefits.

Log on to www.insidedentistryCE.com to take the FREE CE quiz.

occurring injury in permanent teeth. 10,11 Also, studies have reported that 71% to 92% of TDIs occur by age 19. 12

The etiology of dental injuries varies by age. In the 0 to 6 age group, falls predominate.13 As children enter school, falls, collisions with other children and objects, as well as participation in organized physical activities and sports contribute to dental injuries.^{9,14-16} TDIs in the teen and young-adult age group are more the result of sports and motor vehicle accidents.14 Several studies have documented that approximately one third of dental injuries are sports-related.¹⁵⁻²³ Other causes of TDIs include physical abuse, fights, and assaults-often involving alcohol as an aggravating factor.24-26

The pulp can respond to trauma in a limited number of ways. Primarily it can survive, die, or undergo pulp canal obliteration (PCO), often referred to as calcific metamorphosis. $^{\rm 27}\,{\rm The}\,{\rm latter}$ represents a common finding subsequent to luxation injuries. 3.8% to 24%. and root fractures, 69% to 73%.^{2,28-30} The precise mechanism of PCO is not known but disruption of the neurovascular bundle appears to stimulate the rapid formation of hard tissue (dentin or osseous) beginning within the pulp chamber and progressing along the pulp canal walls.³¹ It may present as partial or total obliteration of the pulp canal space. Although radiographs may reveal what appears to be total obliteration of the pulp canal, generally there remains clinical evidence of a pulp canal and pulpal tissue.^{32,33} Clinically, the tooth will appear dark yellow due

CONTINUING EDUCATION

to the increased deposition of underlying dentin. Additionally, there may be a gradual diminution in response to electrical and thermal pulp testing. PCO occurs more frequently in teeth with open apices and in more severe luxation injuries involving displacement.^{2,34} Extrusive and lateral luxation injuries in immature permanent teeth have demonstrated high rates of PCO.35 A recent study by Netto and colleagues reported the chances of PCO in intruded permanent teeth to be six times greater than in mature teeth, open vs closed apex, and that PCO occurred in 26.7% of such injuries.36 PCO can occur in subluxated and crown-fractured teeth, although with less frequency.37

As mentioned previously, PCO is a common occurrence after root fractures. The location of PCO is thought to be indicative of the type of healing. PCO in the apical segment only is suggestive of hard-tissue callus formation, whereas PCO in the coronal segment or in both coronal and apical fracture segments is indicative of connective tissue repair of the fracture.^{2,38}

Pulp necrosis as evidenced by periapical radiolucency is an infrequent sequela to PCO occurring in approximately 7% to 16% of cases; consequently, prophylactic endodontic therapy is not recommended by most authors.^{28,39-41} Teeth with PCO likely have diminished healing capacity, and it is not well established whether a secondary trauma or additional dental treatment causes necrosis. In some instances, such as preparing a tooth with PCO for an abutment, it may be prudent to perform prophylactic endodontic therapy before the definitive

restorative procedure. A recent article by daCunha and colleagues suggests implementing endodontic therapy prior to development of a periapical radiolucency in a tooth with PCO, based on two major considerations: (1) the technical difficulty and complications that may occur in treating these teeth; and (2) their review of a study that demonstrated a 97.9% success rate for teeth treated without periapical radiolucencies vs a 62.5% success rate for teeth treated with periapical radiolucencies.42 Specific clinical situations will dictate clinical decisions; however, given the relatively low incidence of pulp necrosis in teeth with PCO, endodontic treatment usually is not recommended in the absence of a periapical radiolucency or symptoms. Nonetheless, if a periapical lesion develops, endodontic therapy can be both challenging and fraught with complications (Figure 4). The use of operatory microscopes in the hands of a skilled clinician is warranted and improves the chances of a successful outcome.

Most traumas to primary teeth are luxation injuries that frequently result in radiographic evidence of PCO. Although this may or may not result in crown discoloration, it ceases to be a concern for the patient, parent, or clinician as the tooth is eventually exfoliated. The only indication for bleaching primary teeth, which are generally very light, is trauma that caused the tooth to become dark and the patient is being affected psychologically by the darker teeth. There is no indication for endodontic therapy.

In contrast, younger patients who sustain TDIs where development of the permanent tooth is incomplete, PCO in the form of a discolored incisor presents a long-term esthetic challenge. The most conservative approach to managing PCO-induced discoloration is bleaching without endodontic therapy.

Tray Bleaching

There are a number of types of bleaching techniques to consider for both vital and non-vital teeth, but these types may be divided mainly into those performed in-office or those continued at home. With the advent of nightguard vital bleaching involving tray application of 10% carbamide peroxide, a method for bleaching single dark teeth became more readily available, and did not involve the use of highly caustic chemicals.43 The original recommendation for a single dark tooth was to make a non-scalloped. no-reservoir trav. and bleach all the teeth. The tooth that was darker generally took longer, so an "X" was made on that tooth mold of the tray so the patient could continue to bleach that tooth longer than the other teeth. The use of the "X" on the teeth to be bleached was also helpful when the patient already had crowns on some teeth, and placing bleaching material on them was a waste of material. While this tray system was simple and effective, it did not always result in a perfect match of the teeth. All the teeth would lighten, but often the darker tooth was not able to lighten as much as the normal teeth, and the resultant outcome was lighter teeth, but still with one tooth slightly darker than the others. Some authors have recommended using a reservoir on the darker tooth, but the use of reservoirs has not been shown to increase

bleaching efficacy.⁴⁴ It is not possible to "spot bleach" a tooth either, because the bleaching material goes through the enamel and dentin to the pulp in 5 to 15 minutes, and bleaches under restorations and from one surface to the other (facial to lingual). It has also been shown to bleach beyond the borders of the tray, generally to the cementoenamel junction (CEJ), even if the tooth is only partially erupted.

The ideal bleaching tray is fabricated on a horseshoe-shaped cast with no vestibule to provide good adaptation of the bleaching tray material. Also, the cast should be trimmed such that the central incisors are vertical to avoid folds on the facial. One challenge in fabrication of the single-tooth or regular bleaching tray is trimming the cast without abrading either the teeth or the gingiva. This outcome is accomplished by trimming the cast from the base rather than the sides (Figure 5).

Single-Tooth Bleaching Tray

An improvement on this concept is the use of the "single-tooth" bleaching tray when one tooth is darker, but the other teeth are reasonably acceptable (Figure 6). In this tray design, a conventional non-scalloped, no-reservoir tray is fabricated. Then the teeth molds on either side of the dark tooth are removed (Figure 7 and Figure 8). The patient is given one syringe of bleaching material and applies it only to the single dark tooth mold and sleeps in the appliance. Teeth will bleach at different rates and to different color levels. The goal is to determine how light the single dark tooth will bleach first. If the color of the single

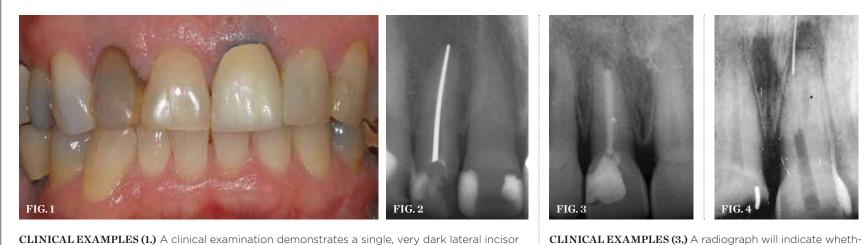

CLINICAL EXAMPLES (1.) A clinical examination demonstrates a single, very dark lateral incisor and a moderately dark central incisor with a crown on the adjacent central incisor and several dark gingival areas. **(2.)** A radiograph finds no pulp chamber in the slightly dark central incisor and a silver point on the darkest lateral incisor. A titrated approach to bleaching was needed using individual tooth treatments.

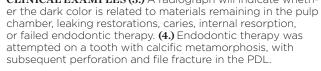

CONTINUING EDUCATION

dark tooth does not get as light as the surrounding teeth, then the other teeth are not bleached (Figure 9) and the closest match has been achieved. If the single dark tooth matches the other teeth then, again, the other teeth are not bleached. Only if the single dark tooth gets lighter than the adjacent teeth should they be bleached, and in that case, daytime bleaching in short intervals should be used to avoid getting the adjacent teeth lighter than the single dark bleached tooth. Generally, the patient should be informed that the bleaching time for the single dark tooth is about 8 weeks, although it is highly variable.

"One challenge in fabrication of the single-tooth or regular bleaching tray is trimming the cast without abrading either the teeth or the gingiva. This outcome is accomplished by trimming the cast from the base rather than the sides."

Endodontically Treated Anterior Teeth

If the dark tooth has already received endodontic therapy, then additional considerations for the discoloration include remaining pulp materials in the pulp chamber, endodontic sealer or filler in the pulp chamber, and dark or leaking restorations in the endodontic access opening, as well as endodontic failure. The type of filler is also important, as silver points require different considerations from gutta-percha fillers. Treatment considerations also may depend on when in the endodontic treatment and subsequent follow-up the tooth was noticed to be dark.

Endodontically treated teeth may be treated from the inside, the outside, or both. The decision for inside or outside depends on a knowledge of what has occurred inside the tooth during the endodontic therapy, as well as the type of restoration used to seal the access opening. The tooth may have received a satisfactory endodontic treatment and been subsequently restored with an acceptable lingual composite that matched the tooth color. However, in subsequent years, the tooth may have discolored (Figure 10). In this situation, the decision for bleaching favors external bleaching, because going inside the tooth to remove the composite will weaken the tooth (Figure 11). However, the choice not to go inside the endodontic tooth depends on whether the treating dentist is aware of the extent to which the pulp chamber was debrided during endodontic therapy, as well as the height in the chamber of the cement and filler.

In-Office Bleaching

In-office bleaching is the oldest form of bleaching. Attempts to bleach single dark teeth date back to the 1800s, and bleaching a single dark tooth was one of the first bleaching research areas.45 A number of materials have been used, but hydrogen peroxide has been the historic favorite. The high concentration of hydrogen peroxide could be applied externally or internally, and often involved heat and light. The classic non-vital in-office bleaching technique involved the placement of 35% hydrogen peroxide into the pulp chamber, and increasing the chemical reaction by the use of heat or light. However, this technique lacks precise control as to the amount of lightening. More critically, when cases of external or internal resorption were evaluated, there were four common concerns listed: 1) teeth had received trauma; 2) high concentrations of peroxide were used; 3) high heat was used to enhance the bleaching, and 4) there was no seal over the gutta-percha. Although the dentist cannot control the trauma. elimination of the other three areas under dental control should be done to lessen the chances of resorption and loss of the tooth. Other possibilities for resorption include the fact that 10% of teeth do not have a connection between the enamel and cementum, with possible percolation of hydrogen peroxide into the surrounding areas, lowering the pH. Using a bleaching product with a higher pH or a salivary catalase are attempts to reduce resorption issues.

Walking Bleach Technique

The change in in-office bleaching led to the next step of "walking bleaching." In this technique, the gutta-percha was removed 2 mm below the CEJ and a

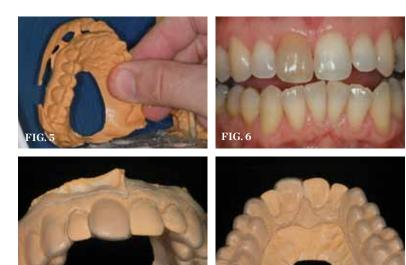

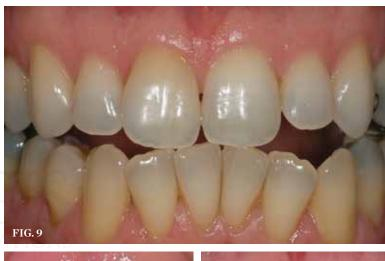

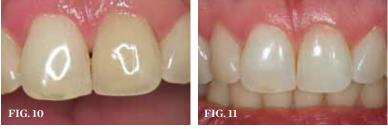

CASE EXAMPLE ONE (5.) Trimming the cast only from the base (with the central incisors horizontal) until the vestibule is removed and a hole occurs in the palate will avoid the danger of damaging teeth from traditional trimming as well as create the best cast for use in a vacuum-former. (6.) A single dark tooth from trauma needs to be examined carefully and evaluated with a radiograph. The safest approach is to bleach this tooth alone until the tooth's response and maximum lightening can be determined. (7.) The "single-tooth" bleaching tray has no reservoir or spacers and extends onto the gingiva 1 mm to 2-mm, but avoids frenum movements. The teeth not to be bleached have the tooth molds removed from the tray while maintaining the intact tray. (8.) The single-tooth bleaching tray extended further onto the palate than the traditional tray to preserve the tray integrity when the adjacent teeth molds were removed from the tray. The tray edges are hidden behind rugae and go onto the tissue in all areas. (9.) A reasonable match was obtained from about 8 weeks of single-tooth bleaching. Often patients discontinue treatment when the single tooth is no longer a mismatch, even if the outcome is not ideal. CASE EXAMPLE TWO (10.) This root canal has been successful for 30 years, but the tooth has become slightly discolored. There is no reason from the radiograph to re-enter the pulp chamber, as this will further weaken the tooth. External bleaching by a single-tooth bleaching tray is indicated (11.) The 10% carbamide peroxide bleaching material was applied externally with the singletooth bleaching tray nightly until the shade of the endodontically treated tooth returned to match the adjacent teeth. Should the tooth re-darken again, the process can be repeated without danger to the tooth. Figure 10 and Figure 11 courtesy of Meigan Johnson.

CONTINUING EDUCATION

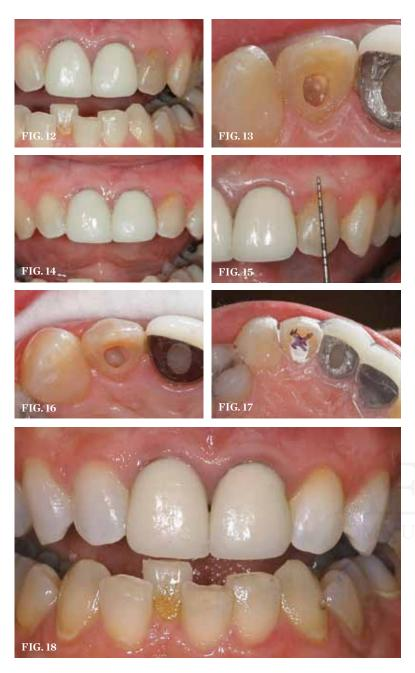

CASE EXAMPLE THREE (12.) The initial examination and radiograph determined that the dark lateral incisor was abscessed. After endodontic therapy, the tooth was then ready for bleaching. Had bleaching been performed without the radiograph, the abscess would have remained untreated and further damaged the tooth. (13.) The endodontic access opening should be enlarged until it can be certain that all the remaining brown pulp tissue has been removed from the lateral walls of the pulp chamber as well as the incisal extent. Pulps that became necrotic when the tooth was young often have pulp chambers much larger than the endodontic access opening. (14.) Even before bleaching the tooth, the removal of the brown necrotic pulp remnants and dental materials makes the tooth much lighter. This occurrence demonstrates how the materials inside the tooth affect the color of the outside. (15.) For internal bleaching, the gutta-percha should be removed 2 mm below the CEJ. (16.) Once the gutta-percha has been removed to the appropriate depth and from the walls of the pulp chamber, the endodontic filler is sealed from the pulp chamber with a resin-modified glass ionomer. Etching is not required for bleaching. (17) The patient may bleach externally (as well as internally) with a full trav rather than a "single-tooth tray" to lighten all the teeth or because there are crowns that will not change color. To identify the dark tooth for additional treatment, an "X" is placed on the tooth mold for the placement of the bleaching material. If the tray is to be worn during the day rather than at night, the "X" should be placed on the lingual. (18.) After the tooth being bleached has reached its maximum lightening, the bleaching process should be stopped for 2 weeks to allow the shade to stabilize and the bond strengths to return to normal. Then an opaque whiter composite can be placed in the chamber if needed to further harmonize the tooth color.

base was applied to seal the endodontic filling material from the pulp chamber. Then, initially, a high concentration of hydrogen peroxide was applied, sealed, and the patient "walked out of the office" while the hydrogen peroxide oxidized the discoloration. This treatment took anywhere from 1 to 6 weekly applications. The challenge was that the high concentration of hydrogen peroxide could be caustic to either the dentist or the patient. Later, this technique evolved into mixing the hydrogen peroxide with sodium perborate to form a mixture that was easier to handle. Sodium perborate breaks down into about a 3% solution of hydrogen peroxide. Finally, the high concentration of hydrogen peroxide was eliminated and sodium perborate alone was used. Internal bleaching treatment was followed by the use of a catalase to neutralize the hydrogen peroxide and elevate the pH around the tooth. With any bleaching treatment, time should be allowed for the shade to stabilize and the oxygen to dissipate from the tooth. If bonding is initiated immediately after bleaching, there is a 25% reduction in bond strengths due to the inhibition of the composite set from the oxygen in the tooth, resulting in shorter enamel tags. It generally takes about 2 weeks or longer for the shade to stabilize and the bond strength to return to normal.

Later, 10% carbamide peroxide was found to be equally as effective as sodium perborate for internal bleaching, at the same concentration, with the additional benefit of causing a rise in pH, which may be beneficial to avoid resorption. A 10% solution of carbamide peroxide is equivalent to 3.5% hydrogen peroxide and 6.5% urea. It is the urea that causes the increase in pH within 5 minutes after application to a level above 8. which cannot be accomplished with hydrogen peroxide alone. Also, the carbamide peroxide has a slower peroxide release and is active longer than hydrogen peroxide. This slower application of peroxide seems to favor the rate of color change. Because trauma is one of the initiators of resorption, that event cannot be totally eliminated. Even teeth that have not been bleached can begin to have resorption, so there is always that possibility. Traumatized teeth should have recall radiographs taken every 1 to 2 years, whether they have been bleached or not.

Inside Bleaching

When performing internal bleaching on a non-vital tooth that has received endodontic therapy, it is important to clean out the inside of the pulp chamber (Figure 12). Often, when endodontic therapy is performed because of trauma, the pulp chamber is large, with high pulp horns. The access opening to the apex may not include debridement of the chamber (Figure 13). The restorative dentist should open the access opening enough to access both the incisal extent as well as the lateral extent of the pulp chamber. Often, removal of the remaining pulp chamber will significantly alter the color of the tooth, even before the bleaching has begun (Figure 14).

Inside-Outside Closed Bleaching

One of the best options for an endodontically treated tooth is to use both the inside and outside techniques in combination. Entering the inside of the tooth will allow removal of any pulp tissue, filler, or cement sealer, as well as discolored restorations in the chamber. The classic walking-bleaching treatment is performed as described above (Figure 15 and Figure 16), then the tooth is temporarily sealed while a single-tooth bleaching tray is fabricated. Bleaching continues at home externally using the single-tooth tray approach until the single dark tooth has reached its maximum lightness (Figure 17). Then the patient waits 2 weeks for the shade to stabilize and the bond strengths to return to normal. Upon return to the dentist, a comparison of the single tooth is made to the adjacent teeth. If the endodontically treated tooth remains slightly darker than the remaining teeth, an opaque stark-white composite is used internally to fill the pulp chamber and provide an additional slight lightening of the tooth (Figure 18). The final orifice is closed with the appropriate colormatched composite to the external portion of the tooth. Some clinicians prefer to use a resin-modified glass ionomer internally to improve the bond to dentin, followed by the traditional composite restoration to close the opening. This approach of both inside and outside bleaching with a closed pulp chamber gives the benefits of both techniques. The inside bleaching segment allows the tooth to be cleaned as well as tempers the final color with a composite

CONTINUING EDUCATION

restoration, while the outside bleaching segment allows the patient to bleach as long as necessary to obtain the maximum whitening of the tooth without returning to the office (Figure 19 and Figure 20). Because a cast already exists for the single-tooth tray, should the single tooth get lighter than adjacent teeth, a new bleaching tray can be fabricated and the patient can use it for day wear to titrate the color to a final match. The average treatment time for single dark teeth seems to be 8 weeks, although there is a wide range of treatment times. While 10% carbamide peroxide is generally used for traditional overnight treatment, higher concentrations may be used once it is determined that sensitivity is not a problem.

Inside-Outside Open Bleaching

In special patients and situations, the dentist may chose to perform inside and outside bleaching while leaving the access opening unrestored. In this situation, the patient injects carbamide peroxide into the pulp chamber and the tray, then seats the tray in the mouth to protect the opening. While this may shorten treatment time due to the continued application of fresh bleaching material, it is essential that the patient be able to perform their part, and also return to the office to have the opening closed. While the tooth will not get any tooth decay during the bleaching process due to the increase in pH afforded by the carbamide peroxide,46 there is the danger that the patient may cease bleaching but not return in a timely fashion to have the orifice sealed. If the office is not equipped to fabricate the additional

single-tooth tray, then the standard replacement of the internal carbamide peroxide is performed weekly, taking 1 to 6 office visits for completion. A provisional restoration maintains the seal, and the patient is instructed to call the office immediately if occlusion or food disrupts the provisional seal.

Bleaching or Crown Decisions

The question is often asked why the anterior endodontically treated tooth is not crowned today as it once was in the past. One reason for the resurgence of bleaching single anterior teeth is that the research has shown that while posterior teeth that have received a root canal should be crowned, anterior teeth should only be crowned if they needed a crown regardless of the endodontic therapy. The reason is because the single greatest predictor of survival of an endodontically treated tooth is the amount of remaining dentin. If an intact anterior tooth has a root canal, the external enamel and dentin is still intact. Preparing the tooth for a crown after the endodontic treatment removes the remaining dentin and results in a premature loss of the tooth. Research has also shown that the post does not strengthen the tooth, and cannot compensate for the loss of dentin. Hence, the tooth has a better prognosis to be bleached and restored with composite than to receive a post, core, and crown.

Conclusion

The single dark tooth is an esthetic challenge regardless of the treatment approach. Bleaching the single tooth alone is the safest, most conservative approach to determining the response of the single tooth before changing the

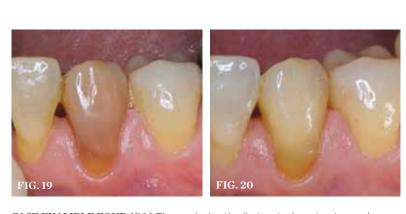

CASE EXAMPLE FOUR ((19.) The endodontically treated canine is much darker than the adjacent teeth, but in this less-esthetic area, a full tray was used to lighten all the teeth. The canine was bleached internally with one treatment and externally to completion. **(20.)** After 3 weeks of external bleaching with 10% carbamide peroxide at night, the adjacent teeth reached their maximum lightness. While the other teeth are slightly lighter than the canine, the color match was much closer and pleasing to the patient.

adjacent tooth colors. A "single-tooth" bleaching tray is the tray of choice for external bleaching. Single dark teeth with calcific metamorphosis should not be treated endodontically unless there are clinical symptoms of pain or radiographic evidence of an abscess.

For internal bleaching of an endodontically treated tooth, a "walking bleach" approach using 10% carbamide peroxide internally seems to afford the safest approach over previous traditional methods. The combination of one internal bleaching appointment to debride the pulp chamber, followed by tray bleaching with a single-tooth tray or full non-scalloped, no reservoir tray provides the flexibility of unlimited time of treatment without incurring significant in-office charges. Additionally, waiting 2 weeks after bleaching for the shade to stabilize and the bond strengths to return to normal and then using internal composite bonding can harmonize final shade discrepancies. Regardless of the technique used for bleaching, a relapse is possible in 1 to 3 years, and is generally best addressed by outside bleaching in a single-tooth tray with 10% carbamide peroxide to re-bleach the tooth until it matches the surrounding teeth.

References

1. Glendor U, Halling A, Andersson L, Eilert-Petersson E. Incidence of traumatic tooth injuries in the county of Västmauland, Sweden. *Swed Dent J*. 1996;20:15-28.

2. Andreasen JO, Andreasen FM, Andersson L. *Textbook and Color Atlas of Traumatic Injuries to the Teeth.* 4th ed. Oxford, England: Blackwell Munskgaard; 2007.

3. Davis GT, Knott SC. Dental trauma in Australia. *Aust Dent J.* 1984;29:217-221.

4. Brunner F, Krasti G, Filippi A. Dental trauma in adults in Switzerland. *Dental Traumatol*. 2009;25:181-184.

5. Glendor U. Epidemiology of traumatic dental injuries—a 12 year review of the literature. *Dent Traumatol*. 2008;24:603-609.

6. Kaste LM, Gift HC, Bhat M, Swango PA. Prevalence of incisor trauma in persons 6-50 years of age: United States, 1988-1991. *J Dent Res*. 1996;75:696-705.

Petti S, Tarsitani G, Arcadi P, et al. The prevalence of anterior tooth trauma in children 6 to 11 years old. *Minerva Stomatol*. 1996;45:213-218.
 Rocha MJ, Cardoso M. Traumatized permanent teeth in Brazilian children at the Federal University of Santa Catarina, Brazil. *Dent Traumatol*. 2001;17:245-249.

9. Flores MT. Traumatic injuries in the primary dentition. *Dent Traumatol*. 2002;18:287-298.

10. Hedegård B, Stalhane I. A study of traumatized permanent teeth in children aged 7-15 years. Part 1. *Swed Dent J.* 1973;66:431-450.
11. Gelbier S. Injured anterior teeth in children. A preliminary discussion. *Br Dent J.* 1967;123:331-335.

12. Davis GT, Knott SC. Dental trauma in Australia. *Aust Dent J.* 1984;29:217-221.

13. Kramer PF, Zembruski C, Ferreira SH, Feldens CA. Traumatic dental injuries in Brazilian preschool children. *Dent Traumatol.* 2003;19:299-303.

14. Skaare AB, Jacobsen I. Dental injuries in Norwegians aged 7-18 years. *Dent Traumatol.* 2003;19:67-71.

 Hosnik A. Emergency treatment of dentoalveolar trauma. *Phys Sports Med*. 2004;32(9):1-10.
 Onetto JE, Flores MT, Garbarino ML. Dental trauma in children and adolescents in Valparaiso, Chile. *Endo Dent Traumatol*. 1999;10:223-227.

17. Cornwell H. Dental trauma due to sport in the pediatric patient. *Calif Dent Assoc J.* 2005; 33(6)457-461.

18. Zerman N, Caralleri G. Traumatic injuries to permanent incisors. *Endod Dent Traumatol*. 1993;9:61-64.

19. Skaare AB, Jacabsen I. Etiological factors related to dental injuries in Norwegians aged 7-18 years. *Dent Traumatol.* 2003;19:304-8.

20. Gassner R, Bösch R, Tulit, Emskoff R. Prevalence of dental trauma in 6000 patients with facial injuries: Implications for treatment. *Oral Surg Oral Med Oral Path Oral Radiol Endod*. 1999;87:27-33.

21. Brunner F, Krasti G, Filippi A. Dental trauma in adults in Switzerland. *Dent Traumatol*. 2009;25:181-184.

22. Promoting oral health: interventions for preventing dental caries, oral and pharyngeal cancers and sports related craniofacial injuries: a report on recommendations of the Task Force on Community Preventive services. *MMWR*. 2001;50(RR21):1-13.

23. Tuli T, Hachl O, Hohlrieder M, et al. Dentofacial trauma in sports accidents. *Gen Dent*. 2002;50(3):274-279.

24. Needleman HL. Orofacial trauma in child abuse: types, prevalence, management and the dental profession. *Pediatr Dent*. 1986;8:71-80.
25. Dimitroulis G, Eyre J. A 7-year review of maxillofacial trauma in a central London hospital. *Br Dent J*. 1991;170:300-302.

26. Perkeentupa U, Laukkanen P, Veijola J, et al. Increased lifetime prevalence of dental trauma is associated with previous non-dental injuries, mental distress and high alcohol consumption. *Dent Traumatol.* 2001;17:10-16.

27. Feiglin B. Dental pulp response to traumatic injuries—a retrospective analysis with case reports. *Endod Dent Traumatol*, 1996;12:1-8.
28. Amir FA, Gutmann JL, Witherspoon DE.

Calcific metamorphosis: a challenge in endodontic diagnosis and treatment. Quintessence Int. 2001;32:447-455.

29. Andreasen J. Luxation of permanent teeth due to trauma. Scand J Dent Res. 1970;78:273-286. $30.\,\mathrm{Andreasen}\,\mathrm{FM},\mathrm{Yu}\,\mathrm{Z},\mathrm{Thomsen}\,\mathrm{BL},\mathrm{Andersen}$ PK. The occurrence of pulp canal obliteration after luxation injuries in the permanent dentition. Endod Dent Traumatol. 1987;3:103-15.

31. Robertson A, Andreasen FM, Bergenholtz G, et al. Incidence of pulp necrosis subsequent to pulp canal obliteration from trauma to permanent incisors. J Endod. 1996;22:557-606. 32. Kuyk JK, Walton RE. Comparison of the $radiographic \, appearance \, of \, root \, canal \, size \, to \, its$ actual diameter. J Endod. 1990:16(11):528-533. 33. Piatteli A. Generalized "complete" calcific degeneration or pulp obliteration. Endod Dent Traumatol. 1992;8:259-263.

34. Jacobsen I, Kerekes K. Long term prognosis of traumatized permanent anterior teeth showing calcifying processes in the pulp cavity. Scand J Dent Res. 1977;85(7):588-598.

35. Holcomb JB, Gregory WB Jr. Calcific metamorphosis of the pulp; its incidence and treatment. Oral Surg Oral Med Oral Pathol. 1967;24(6):825-830.

36. Netto JJ, Gondim JO, deCarralho FM, Giro EM. Longitudinal clinical and radiographic evaluations of severely intruded permanent incisors in a pediatric population. Dent Traumatol. 2009:25(5):510-514.

37. Robertson A. A retrospective evaluation of patients with uncomplicated crown fractures and luxation injuries. Endod Dent Traumatol. 1998.14.245-256

38. Andreasen FM, Andreasen JO, Bayer T. Prognosis of root fractured permanent incisors: prediction of healing modalities. Endod Dent Traumatol. 1989:5:11-22.

39. Schindler WG, Gullickson DC. Rationale for the management of calcific metamorphosis secondary to traumatic injuries. J Endod. 1988;14(8):408-412.

40. Smith JW. Calcific metamorphosis: a treatment dilemma. Oral Surg Oral Med Oral Pathol. 1982;54(4):441-444.

41. Akertblon A, Hasselgren G. The prognosis for endodontic treatment of obliterated root canals. J Endod. 1988;14(11)565-567.

42. daCunho FM. deSouza IM. Monnerat J. Pulp canal obliteration subsequent to trauma: perforation management with M.T.A. followed by canal localization and obturation. Brazilian J Dent Traumatol. 2009;1(2):64-68.

43. Haywood VB. Tooth Whitening: Indications and Outcomes of Nightguard Vital Bleaching. Hanover Park, Ill: Quintessence; 2007.

44. Havwood VB. The "bottom line" on bleaching 2008. Inside Dentistry. 2008:4(2):82-89. 45. Haywood VB. History, safety, and effectiveness of current bleaching techniques and applications of the nightguard vital bleaching technique. Quintessence Int. 1992;23:471-488. 46. Haywood VB. Orthodontic caries control and bleaching. Inside Dentistry. 2010;6(4):36-50.

CONTINUING EDUCATION

QUIZ

Log on to www.insidedentistryCE.com to take this FREE CE quiz.

Bleaching the Single Dark Tooth

By Van B. Haywood, DMD; and Anthony J. DiAngelis, DMD, MPH

AEGIS Publications, LLC, provides 2 hours of FREE Continuing Education credit for this article for those who wish to document their continuing education efforts. To participate in this CE lesson, please log on to www.insidedentistryCE.com, where you may further review this lesson and test online. Log on now, take the CE quiz and, upon successful completion, print your certificate immediately! For more information, please call 877-4-AEGIS-1.

0	How long can it take after the trauma before any pulpal problems develop?	7	What percer
	 A. 1 to 20 days B. 1 to 20 weeks C. 1 to 20 months D. 1 to 20 years 		6.5% urea? A. 3.5% B. 5% C. 10% D. 17%
2	Approximately what percentage of children has sustained a TDI to their primary dentition? A. 10% B. 30% C. 50%	8	If an endodo darker than outside close is used inter
3	D. 70% In the 0 to 6 age group, which category of injuries predominates?		A. an opa B. a clear C. a glass incorp
	 A. motor vehicle accidents B. sports activities C. falls D. collisions with other children 	9	D. a glass incorp To perform i while leaving
4	Although radiographs may reveal what appears to be total obliteration of the pulp canal, generally there remains:		injects carba and the tray, protect the o
	 A. gram-positive bacteria in the pulp horn. B. gram-negative bacteria in the pulp horn. C. at least one patent furcation. D. clinical evidence of a pulp canal and pulpal tissue. 		A. the de B. the as C. the pa D. it worl tion fr
5	Bleaching material goes through the enamel and dentin to the pulp in:	10	Anterior tee bleaching if:
	 A. 5 to 15 seconds. B. 5 to 15 minutes. C. 5 to 15 hours. D. 5 to 15 days. 		A. there iB. there iC. they n endodD. poster
6	Endodontically treated teeth may be treated from the: A. inside only. B. outside only. C. both inside and outside.		

D. neither inside or outside.

AEGIS Publications, LLC, is an ADA CERP Recognized Provider. ADA CERP is a service of the American Dental Association to assist dental professionals in identifying quality providers of continuing dental education. ADA CERP does not approve or endorse individual courses or instructors, nor does it imply acceptance of credit hours by boards of dentistry. Concerns or complaints about a CE provider may be directed to the provider or to ADA CERP at www.ada.org/goto/cerp

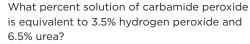

ntically treated tooth remains slightly the remaining teeth after insideed bleaching, which of the following nally to fill the pulp chamber?

- aque stark-white composite
- r, transparent resin
- s ionomer with carbamide peroxide orated
- s ionomer with hydrogen peroxide orated

inside and outside bleaching g the access opening unrestored, who mide peroxide into the pulp chamber then seats the tray in the mouth to openina?

- entist
- sistant
- tient
- ks by diffusion of a high concentraom the outside

th should only be crowned instead of

- is a high lip line.
- is a low lip line.
- eeded a crown regardless of the lotic therapy.
- rior teeth are missing



CONTINUING EDUCATION

MAIL IN ANSWER FORM

į

Inside Dentistry is committed to your Continuing Education efforts.We are pleased to offer you another avenue for obtaining credits for your Continuing Education lessons. In addition to our FREE CE on our Web site, www.insidedentistryce.com, we are now offering a mail-in option to our readers who prefer to send in their tests for scoring. For a nominal fee of \$28 (\$14 per credit) to cover administrative and handling costs, your test will be graded and your certificate will be sent to you in the mail. Simply use this page for your answers, fill it out completely, and send it along with your check or credit card information

	enti	ISTI	y						Bleaching	SEPTEM	
0	A	B	C		D		6	A	B	C	D
2	A	B	C		D		7	A	B	C	
3		B	C		D		8	A	B	C	D
4	A	B	C		D		9	A	B	C	
5	A	B	C		D		10	A	B	C	
	Mastercard			1033			Total an				
(PLEASE PRIN LAST 4 DI	RE COR			ATI	AG)A Numb 5D Numb	er		DATE		
SIGNATUR (PLEASE PRIN LAST 4 DI The Month	RE CON NT CLEARLY) IGITS OR SSN h and Day (not	t year) of Birth	h. Exan	ATI	AG nuary 23	5D Numb is 01/23	er				
SIGNATUR (PLEASE PRIN LAST 4 DI The Montil NAME ADDRESS CITY	RE CON NT CLEARLY) IGITS OR SSN h and Day (not	t year) of Birt	h. Exan	pleted fc nent, 104 =ax: 215-	AG nuary 23 _ DAYTIME orms with 4 Pheasar -504-1502	5D Numb is 01/23 PHONE your pay at Run, Su 2 Phon	er er Month/ ment to: Al	EGIS Com vtown, P4	DATE	5	
SIGNATUR (PLEASE PRIN LAST 4 DI The Montil NAME ADDRESS CITY STATE PROGRAM Please circle	RE COT	Please ma CE D RVICES: By N	h. Exan	oleted fc enent, 104 =ax: 215- ner Serv	AG nuary 23 _ DAYTIME orms with 4 Pheasar -504-150 vice Ques	5D Numb is 01/23 PHONE your pay at Run, Su 2 Phon	er Month/ ment to: Al ite 105, Nev e-in: 877-42	EGIS Com vtown, P4	DATE	5	
SIGNATUR (PLEASE PRIN LAST 4 DI The Montil NAME ADDRESS CITY STATE PROGRAM Please circle (4 = Strong	RE INT CLEARLY) IGITS OR SSN IGITS OR SSN Ih and Day (not Compared to the second secon	Please ma CE D RVICES: By N	h. Exan	oleted fc enent, 104 =ax: 215- ner Serv	AG nuary 23 _ DAYTIME orms with 4 Pheasar -504-150 vice Ques	5D Numb is 01/23 PHONE your pay at Run, Su 2 Phon ttions? Ple	er Month/ ment to: Al ite 105, Nev e-in: 877-42	EGIS Com vtown, P4 23-4471 (9 7-423-44	DATE	5	riday)
SIGNATUR (PLEASE PRIN LAST 4 DI The Month NAME ADDRESS CITY STATE PROGRAM Please circle (4 = Strong 1. Clarity c	RE NT CLEARLY) IGITS OR SSN IGITS OR SSN	Please ma CE D RVICES: By N N greement with	h. Exan il comp epartm Mail F Custor the follo	obleted fc nent, 104 Fax: 215- mer Serv	AG nuary 23 _ DAYTIME orms with 4 Pheasar -504-150: vice Ques tements.	5D Numb is 01/23 PHONE your pay nt Run, Su 2 Phon titions? Pla	er Month/ Month/ ment to: Al ite 105, Nev e-in: 877-42 ease Call 87	EGIS Com vtown, PA 23-4471 (9 7-423-44	DATE	5 , Monday - Fi	riday)
SIGNATUR (PLEASE PRIN LAST 4 DI The Montil NAME ADDRESS CITY STATE STATE Please circle (4 = Strong 1. Clarity c 2. Usefuln 3. Benefit	RE INT CLEARLY) IGITS OR SSN In and Day (not in and D	Please ma CE D RVICES: By N greement with rongly Disagree	h. Exan h. Exan il comp epartm Mail f Custor the follo a) 4 4 4	ATT hple, Jan bleted for hent, 104 =ax: 215- mer Serv wing stat 3 2 3 2 3 2 3 2	AG nuary 23 DAYTIME orms with 4 Pheasar -504-150 vice Ques tements. 1 0 1 0 1 0	BD Numb is 01/23 PHONE your pay tt Run, Su 2 Phon ttions? Plu 8 9 9 er	er Month/ Month/ ment to: Affite 105, Nev e-in: 877-42 ease Call 87 Relevance Did this les	EGIS Com vtown, PA 23-4471 (s 7-423-44	DATE	s , Monday - Fr 4 3 Yes	riday) 2 1 No
SIGNATUR (PLEASE PRIN LAST 4 DI The MontI NAME ADDRESS CITY STATE STATE Please circle (4 = Strong 1. Clarity of 2. Usefuln 3. Benefit 4. Usefuln	RE INT CLEARLY) IGITS OR SSN In and Day (not in and D	Please ma CE D RVICES: By N N greement with ongly Disagree atent al practice erences	h. Exan il comp epartm Mail F Custor the follo a 4 4 4 4 4	ATT hple, Jan bleted fc hent, 104 Fax: 215- her Serv wing stat 3 2 3 2 3 2 3 2 3 2 3 2	AG nuary 23 DAYTIME orms with 4 Pheasar -504-150 vice Ques tements. 1 0 1 0 1 0 1 0	BD Numb is 01/23 PHONE your pay tt Run, Su 2 Phon stions? Plo tions? Plo 8 9 ev ev 10	er Month/ Month/ ment to: Affite 105, New e-in: 877-42 ease Call 87 Relevance Did this les ducational c	EGIS Com vtown, PA 23-4471 (s 7-423-44	DATE	5 , Monday - Fr	riday)
SIGNATUR (PLEASE PRIM LAST 4 DI The MontI NAME ADDRESS CITY STATE STATE PROGRAM Please circle (4 = Strong 1. Clarity c 2. Usefuln 3. Benefit 4. Usefuln 5. Quality	RE INT CLEARLY) IGITS OR SSN In and Day (not in and D	Please ma CE D Please ma CE D RVICES: By N N greement with rongly Disagree atent al practice erences presentation	h. Exan il comp epartm Mail F Custor the follo a 4 4 4 4 4	ATT hple, Jan bleted for hent, 104 =ax: 215- mer Serv wing stat 3 2 3 2 3 2 3 2	AG nuary 23 DAYTIME orms with 4 Pheasar -504-150 vice Ques tements. 1 0 1 0 1 0	BD Numb is 01/23 PHONE your pay nt Run, Su 2 Phon stions? Ple 8 9 ev 10 10 11 11 11 11 11 11 11 11 11 11 11	er Month/ ment to: Ali ite 105, Nev e-in: 877-42 ease Call 87 Relevance Did this les ducational co D. Did this an formation?	EGIS Com vtown, PA 23-4471 (9 7-423-44 of review sson achie objectives rticle pres	DATE	s , Monday - Fr 4 3 Yes	riday) 2 1 No